Middle East Journal of Cancer; January 2021; 12(1): 69-78

# An Investigation of the Pathology Report of Prostate Cancer Patients with Radical Prostatectomy in Southern Iran: A Crosssectional Study

Ali Ariafar<sup>\*,\*\*</sup>, MD, Shahryar Zeighami<sup>\*,\*\*</sup>, MD, Mehdi Salehipour<sup>\*,\*\*</sup>, MD, Faisal Ahmed<sup>\*,\*\*\*</sup>, MD, Zahra Shahabi<sup>\*</sup>, MD, Hossein-Ali Nikbakht<sup>\*\*\*\*</sup>, PhD

\*Department of Urology, School of Medicine, Shiraz University of Medical Sciences, Shiraz, Iran

\*\*Urology Oncology Research Center, Shiraz University of Medical Sciences, Shiraz, Iran \*\*\*Department of Urology, School of Medicine, Ibb University of Medical Sciences, Ibb, Yemen

\*\*\*\*Social Determinates of Health Research Center, Health Research Institute, Babol University of Medical Sciences, Babol, Iran

Please cite this article as: Ariafar A, Zeighami S, Salehipour M, Ahmed F, Shahabi Z, Nikbakht HA. An investigation of the pathology report of prostate cancer patients with radical prostatectomy in southern Iran: A cross-sectional study. Middle East J Cancer. 2021;12(1):69-78. doi: 10.30476/mejc.2020. 82414.1088.

\*Corresponding Author: Faisal Ahmed, MD Dar Alshefa Hospital, Taiz Street, Ibb, Yemen Tel: +967776089579 Email: fmaaa2006@yahoo.com



Abstract

**Background:** Prostate cancer is a major malignancy worldwide among men; it is the fourth leading cancer in both genders. This study investigated the pathologic factors of radical prostatectomy (RP) specimens.

**Method:** About 578 men underwent RP during five years in Shiraz University hospitals. We recorded the following clincopathological parameters: tumor type and stage, Gleason score (GS), grade, tertiary pattern, ISUP, surgical margin, lymph node (LN) involvement, lymphovascular invasion, seminal vesicle involvement, extraprostatic extension (EPE), vas deferens invasion, perineural and pseudocapsular invasion, bladder neck involvement, and age.

**Results:** The mean age of participants was  $63.87 \pm 6.95$  years. Most had pathologic T2N0Mx (73 %) diseases; the most GS was low-risk GS  $\leq 6$  (47.4%). Surgical margin status was free of tumors in 72.5% and among those with positive margins; the most involved site was the apex in 18.3%. Single and dual LN involvements were the most prevalent patterns. 5.9% of the patients had EPE. We found perineural and pseudocapsular invasions in 59.9% and 29.9%, respectively. There was a strong correlation between the clincopathological parameters, stage, and ISUP. Perineural invasion, pseudocapsular invasion, and tertiary pattern 5 increased with advanced age (P < 0.0001). The GS 8 to 10 increased with the increase in age (P = 0.001).

**Conclusion:** A strong correlation existed between the clincopathological parameters, stage, and ISUP. Additionally, perineural and pseudocapsular involvement and tertiary pattern 5 had a strong relationship with advanced age.

Keywords: Prostate cancer, Radical prostatectomy, Pathology

#### Introduction

Prostate cancer is a major malignancy worldwide among men and the fourth leading cancer in both genders.<sup>1</sup> The incidence rate is obtained based on the geographical area and ethnic group. African-American men showed the highest incidence rate (234.6:100, 000), earlier age onset of prostate cancer, and more aggressive presentation and pathology (tumor volume, more advanced stage, higher Gleason score, and higher prostate specific antigen (PSA) levels).<sup>2-4</sup> The incidence of prostate cancer is 9.6:100,000 in Iran, which is more than several countries in Asia.<sup>5, 6</sup> From an epidemiologic aspect, since 1992, the incidence trend of prostate cancer has been dramatically increasing by approximately 1% annually. This is partially due to early detection through screening modalities comprising serum PSA, which is the most important factor, digital rectal examination, and transrectal ultrasonography.<sup>7-10</sup>

Several factors are involved in selecting the treatment of choice. Among these factors mention can be made of pretreatment serum PSA, digital rectal examination, tumor, node, and metastasis (TNM), histologic grading (Gleason score/grade

group), molecular and genomic profile of the tumor, extraprostatic extension and metastases by imaging studies, symptomatic appearance, probable complications of each procedure, patient's preferences, and general conditions affecting treatment tolerance, including age, life expectancy, and presence of comorbidities.<sup>11</sup>

Accurate data from the histopathological examination of radical prostatectomy (RP) specimens play a pivotal role in predicting the risk of recurrence, surveillance, and decided to adjuvant radiotherapy or hormonal therapy. Structured pathology report regarding all components of specimen was shown to significantly enhance the competence and quality of data provided for clinicians and was recommended in North America and the United Kingdom.<sup>12</sup> Therefore, we aimed to review the prognostic factors derived from the pathological examination of radical prostatectomy in a cross-sectional study.

#### **Material and Methods**

#### Ethics statement

The Ethics Committee of Shiraz University of Medical Sciences approved this study with the

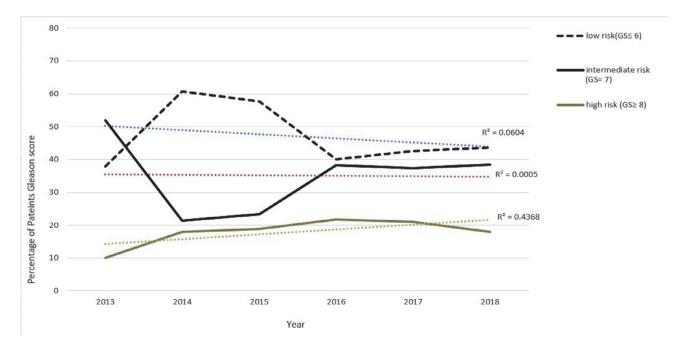

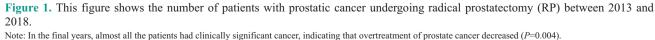

Table 1. Patients and tumor characteristics		
Age (years) ± SD	$63.90 \pm 6.95$	
Gleason score		
Low risk≤6	274 (47.4%)	
Intermediated risk $= 7$	195(33.7%)	
High risk≥ 8	109(18.9%)	
ISUP grade group		
I (GS 3+3)	277 (47.9%)	
II (GS 3+4)	158 (27.3%)	
III (GS 4+3)	34 (5.9 %)	
IV (GS 4+4, 3+5, or 5+3)	65 (11.2%)	
V (GS 4+5, 5+4, or 5+5)	44 (7.6%)	
Tertiary pattern 5	45 (7.8 %)	
PT- stage		
T2Nx	63 (10.6 %)	
T2N0	422 (73 %)	
T2N1	10 (1.7%)	
T3aNx	1 (0.2%)	
T3aN0	17 (2.9%)	
T3aN1	1 (0.2%)	
T3bNx	3 (0.5%)	
T3bN0	41 (7%)	
T3bN1	20 (3.4%)	
SD: standard deviation; ISOP: International society for urologic pathologists		

code of: 17229. Additionally, patients signed written informed consent for participation in our study.

#### Data inclusion

In this retrospective study, we enrolled consecutive patients with prostate cancer, treated with radical prostatectomy between March 2013 and March 2018 in Shiraz University hospitals. Our prostate cancer database prospectively collected clinical and pathological data from patients undergoing RP. We excluded patients who had received neoadjuvant hormonal therapy and previous radiotherapy and had oligometastatic prostatic cancer.

#### **Data gathering**

We gathered the following tumor characteristic variables from the patients' medical records and pathology reports: tumor type, Gleason score and grade, tertiary pattern, the International Society for Urologic Pathologists (ISUP) grade group, tumor stage, surgical margin, lymph node involvement, lymphovascular invasion (LVI), seminal vesicle involvement, extraprostatic extension, vas deferens invasion, perineural invasion, pseudocapsular invasion, bladder neck involvement, and age.

#### Statistical analysis

The mean $\pm$ SD and frequency percentage described the quantitative and qualitative variables. We assessed the normality assumption of the variables in the study by the Kolmogorov-Smirnov test. For comparison, we either considered the equality of the two mean values in qualitative variables and default equality of variances of independent t-test or applied the non-parametric Mann-Whitney U test. To evaluate the correlation between variables, we utilized Pearson's correlation coefficient. *P*-values less than 0.05 were statistically significant. The statistical software SPSS version 22 analyzed the data.

#### **Results**

#### Patient's characteristics

During the study period, we identified a total of 578 patients meeting our criteria. The mean age of participants was  $63.87 \pm 6.95$  years. All the detected tumors were adenocarcinoma. Most had pathologic T2N0Mx (73 %) diseases; the most Gleason score was low risk GS  $\leq 6$  (47.4%). Approximately 7.65% of the patients showed tertiary pattern 5 in the specimen. Table 1 shows the patients and tumor characteristics, stage, and grade distribution.

Additionally, in recent years, almost all the patients had clinically significant cancer, suggesting that the overtreatment of prostate cancer decreased (P=0.004) (Figure 1).

#### Clincopathological parameters

Prostate involved by tumor was equal to or less than 50% space in 87%. The surgical margin status was free of tumors in 72.5% and among those with positive margins; the most involved site was the prostate apex 18.3%. Moreover, only 11.9% of the patients had positive lymphovascular invasion.

The mean dissected lymph node (LN) was 8.4  $\pm$  5.2. About 94% of the dissected LNs were free of involvements. Single and dual LN involvements were the most prevalent involvement patterns.

Additionally, the right side involvement was slightly higher than the left side (4.5% vs. 3.9%).

Around 5.9% of the patients had extraprostatic extension (EPE). Perineural and pseudocapsular invasions existed in 59.9% and 29.9%, respectively.

The pattern of vas deferens invasion was mostly bilateral (1.7%). However, the left side involvement was higher than the right side (0.9% vs 0.4%). We observed this pattern in seminal vesicle invasion (bilateral: 6.4%; left: 2.9%; right: 1.6%). Table 2 shows the Clincopathological parameters.

# *Relationship of age, ISUP grade group, and TNM stage with other pathological parameters*

There was a strong correlation between clincopathological parameters, stage, and ISUP grade group. However, only perineural invasion, pseudocapsular invasion, and tertiary pattern 5 significantly increased with advanced age (P<0.0001) (Table 3). The probability of a Gleason score of 8 to 10 or high-risk disease significantly increased with the increase in age [66.7±6.78 vs 62.87±6.82 years, P=0.001] (Figure 2). Furthermore, a strong association existed between clincopathological parameters and ISUP subgroups (Table 4).

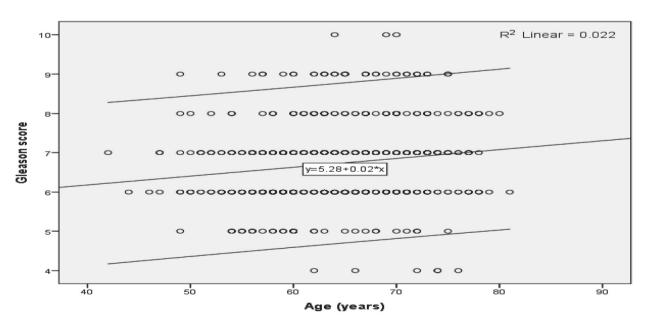

Figure 2. This figure shows the correlation between age and Gleason grade 8.

Table 2. Clincopathological parameters	
Tissue involved by tumor	
> 50%	75 (13%)
$\leq 50\%$	503 (87%)
Surgical margin	
Free of tumor	419 (72.5%)
Apex	106 (18.3%)
Base	27 (4.7%)
Apex and base	24 (4.2%)
Left posterolateral	1 (0.2%)
Base and left posterolateral	1 (0.2%)
LVI*	70 (12.1%)
LN* dissected± SD	$8.4 \pm 5.2$
EPE*	34 (5.9%)
Seminal vesicle invasion	
Right	9 (1.6%)
Left	17 (2.9%)
Bilateral	37 (6.4%)
Vas deferens invasion	
Right	2 (0.3%)
Left	5 (0.9%)
Bilateral	10 (1.7%)
Perineural invasion	346 (59.9%)
Pseudocapsular invasion	173 (29.9%)
*LN=lymph node; EPE= extra prostatic extension; LVI= lymphovascular invasion	

### Discussion

In this study, the most prevalent pathologic stage was T2. Similarly, the most prevalent pattern of Gleason score was low-risk  $GS \le 6$ , about 47.4%. It can be concluded that most participants in our study did not have a poor prognosis or advanced tumors. The potential explanation for our finding is the effective screening system; traditionally, patients with low or intermediate GS do not accept active surveillance and they chose the radical prostatectomy option. A recently published study recommended active surveillance for most patients with low-risk (Gleason score  $\leq$ 6) localized prostate cancer; also, factors such as younger age, prostate cancer volume, patient preference, and ethnicity should be considered when making management decisions.13

However, in recent years, almost all the patients

had a clinically significant cancer, suggesting that overtreatment of prostate cancer decreased. In addition, our data showed that advanced age had a relationship with high-risk disease or probability of high Gleason score (8-10). Muralida et al. concluded that older men had a very high probability of high-grade or high-risk of prostate cancer.<sup>14</sup>

Moreover, all clinicopathologic parameters were significantly more likely to have a higher TNM and ISUP grade. However, advanced age had a significant association with perineural invasion, pseudocapsular involvement, and tertiary pattern.

ISUP is based on prognostic behavior of prostate cancers with various Gleason scores that are separated by probability of five-year biochemical recurrences (BCR) following RP.

Table 3. Relationship between age, ISUP* grade group, and TNM* stage with clincopathological parameters						
	Age	ISUP grade group	TNM stage			
ISUP grade group <sup>a</sup>	< 0.0001 [0.16]	-	-			
TNM stage <sup>a</sup>	0.27 [0.04]	< 0.0001 [0.42]	-			
LN* involvement <sup>b</sup>	0.29 [65.1 vs. 63.7]	< 0.0001 [3.7 vs. 1.9]	< 0.0001 [5.9 vs. 1.6]			
Seminal vesicle invasion <sup>b</sup>	0.13 [62.5 vs. 63.]	< 0.0001 [3.5 vs. 1.8]	< 0.0001 [7.2 vs. 1]			
Vas deferens invasion <sup>b</sup>	0.41 [62.5 vs. 63.8]	< 0.0001 [3.1 vs. 2.0]	< 0.0001 [7.4 vs. 1.5]			
Extraprostatic involvement <sup>b</sup>	0.24 [65.2 vs. 63.1]	< 0.0001 [3.4 vs. 1.9]	< 0.0001 [6.2 vs. 1.4]			
Perineural invasion <sup>b</sup>	0.02 [64.4 vs. 63.1]	< 0.0001 [2.4 vs. 1.4]	< 0.0001 [2.1 vs. 1.0]			
Pseudocapsular invasion <sup>b</sup>	0.006 [65.1 vs. 63.3]	< 0.0001 [2.6 vs. 1.7]	< 0.0001 [2.7 vs. 1.2]			
Tertiary pattern 5 <sup>b</sup>	< 0.0001 [65.7 vs. 63.5]	< 0.0001 [3.0 vs. 1.8]	< 0.0001 [2.8 vs. 1.4]			
Surgical margin <sup>b</sup>	0.07 [64.7 vs. 63.5]	< 0.0001 [2.6 vs. 1.8]	< 0.0001 [2.7 vs. 1.3]			
Bladder neck involvement <sup>b</sup>	0.066 [63.9 vs. 63.0]	0.072 [2.7 vs. 2.0]	< 0.0001 [4.8 vs. 1.6]			
Lymphovascular invasion <sup>b</sup>	0.63 [64.27 vs. 63.8]	< 0.0001 [2.9 vs. 1.9]	< 0.0001 [3.8 vs. 1.4]			
a: Pearson's correlation coefficient test (P-value [r coefficient]); b: Independent t-test or Mann-Whitney test (P-value [positive gp vs, negative gp]).						

\* ISUP=The International Society for Urologic Pathologists; LN= lymph node; TNM= tumor, node and metastasis

According to this grading system, prognostic grade group 1 included all prostate cancers with Gleason scores of 6 (or less), which are indolent cancers, in which only active surveillance can be considered. Prognostic grade group 1 and score 6 cancers had individual discrete, well-formed glands and demonstrated a 96% probability of five-year BCR-free progression following RP. Prognostic grade group 2 consisted of tumors with score 3+4=7, predominantly composed of well-formed glands with fewer components of poorly formed, fused, and cribriform glands. The prognostic grade group 2 showed 88% probability of five-year BCR-free progression following RP. Prognostic grade group 3 was comprised of cancers with score 4+3=7, predominantly showing poorly formed, fused, and cribriform glands with fewer components of well-formed glands. Prognostic grade group 3 cancers revealed 63% probability of five-year BCR-free progression after RP. Prognostic grade group 4 included cancers with score 4+4=8, or 3+5=8, or 5+3=8. These cancers showed only poorly formed, fused, and cribriform glands (4+4=8), or they indicated predominantly well-formed glands and fewer components lacking any glands (3+5=8), or they predominantly lacked glands and showed only fewer components of well-formed glands (5+3=8). The prognostic grade group 4 (score 8) cancers behaved similarly whether they were 4+4=8, or 3+5=8, or 5+3=8 and demonstrated 48%probability of 5-year BCR-free progression

following RP. Prognostic grade group 5 comprised cancers with score 4+5=9, 5+4=9, and 5+5=10. These tumors showed complete lack of gland formation (or with necrosis) with poorly formed, fused, and cribriform glands (4+5=9 or 5+4=9)or complete lack of gland formation (5+5=10). All the prognostic grade group 5 cancers behaved similarly whether 4+5=9, or 5+4=9, or 5+5=10: they showed 26% probability of five-year BCRfree progression after RP. However, we did not assess the correlation between clinicopathologic parameters and survival rate. Therefore, we recommended that the five-year survival of the same population should be reported.<sup>15, 16</sup>

Our study revealed that 7.65% of the patients had tertiary pattern 5 in RP specimens. There is still controversy as to whether tertiary pattern 5 is associated with aggressive pathological features predictive of advanced pathological stage, worse outcome, and biochemical recurrence-free survival.17,18

In a large population of patients undergone open radical prostatectomy, positive surgical margin rates were 27.6% and the apex was the most common location of positive surgical margin,<sup>19</sup> which is in line with the present study.

In addition, a recently published study suggested that the presence of positive surgical margin was a poor prognostic factor for patients with prostate cancer.<sup>20</sup>

In our study, about 29.9% of the patients had pseudocapsular invasions. Those patients were

ISUP* grade group (N=578)								<i>P</i> -value
Variable	Subgroup	Total	1 (n=277)	2 (n=158)	3 (n=34)	4 (n=65)	5 (n=44)	
Age (year) <sup>a</sup>	-	-	62.87±6.81	64.16±7.01	63.85±6.70	66.65±7.36	65.45±5.82	0.001
Lymph node	No involvement	479(93.9)	239(99.6)	133(95.7)	26(89.7)	51(83.6)	30(73.2)	< 0.0001
involvement <sup>b</sup>	involvement	31(6.1)	1(0.4)	6(4.3)	3(10.3)	10(16.4)	11(26.8)	
Seminal vesicle	No	515(89.1)	274(98.9)	139(88.0)	28(82.4)	52(80.0)	22(50.0)	< 0.0001
invasion <sup>b</sup>	Yes	63(10.9)	3(1.1)	19(12.0)	6(17.6)	13(20.0)	22(50.0)	
Vas deferens	No	561(97.1)	276(99.6)	152(96.2)	31(91.2)	62(95.4)	40(90.9)	< 0.0001
invasion <sup>b</sup>	Yes	17(2.9)	1(0.4)	6(3.8)	3(8.8)	3(4.6)	4(9.1)	
Extraprostatic	Not seen	544(94.1)	273(98.6)	151(95.6)	32(94.1)	53(81.5)	35(79.5)	< 0.0001
involvement <sup>b</sup>	Yes	34(5.9)	4(1.4)	7(4.4)	2(5.9)	12(18.5)	9(20.5)	
Perineural	Not seen	232(40.1)	156(56.3)	59(37.3)	5(14.7)	7(10.8)	5(11.4)	< 0.0001
invasion <sup>b</sup>	Yes	346(59.9)	121(43.7)	99(62.7)	29(85.3)	58(89.2)	39(88.6)	
Pseudocapsular	Not seen	405(70.1)	234(84.5)	103(65.2)	19(55.9)	30(46.2)	19(43.2)	< 0.0001
invasion <sup>b</sup>	Yes	173(29.9).	43(15.5)	55(34.8)	15(44.1)	35(53.8)	25(56.8)	
Tertiary pattern 5 <sup>b</sup>	No	487(84.3)	263(94.9)	132(83.5)	25(73.5)	37(56.9)	30(68.2)	< 0.0001
	Yes	91(15.7)	14(5.1)	26(16.5)	9(26.5)	28(43.1)	14(31.8)	
Surgical margin <sup>b</sup>	Free of tumor	419(72.5)	231(83.4)	111(70.3)	21(61.8)	34(52.3)	22(50.0)	< 0.0001
- 0	Tumor involvement	159(27.5)	46(16.6)	47(29.7)	13(38.2)	31(47.7)	22(50.0)	
bladder neck	No	567(98.1)	276(99.6)	153(96.8)	32(94.1)	63(96.9)	43(97.7)	0.021
involvement b	Yes	11(1.9)	1(0.4)	5(3.2)	2(5.9)	2(3.1)	1(2.3)	

ased on chi-square test, frequency (relative frequency)

\*ISUP= International Society for Urologic Pathologists; Grade group 1: Gleason scores of 6 or less, Grade group 2: Gleason scores of 3+4=7, Grade group 3: Gleason scores of 4+3=7, Grade group 4: Gleason Scores of 4+4=8, 3+5=8, 5+3=8, Grade group 5: Gleason Scores of 4+5=9, 5+4=9, 5+5=10

in the more advanced grade group or stages compared with negative pseudocapsule invasion. The studies in this field are few and far between, and some studies reported that was not a pathological feature associated with an adverse outcome after prostatectomy; however, based on some meta-analyses, it might be concluded that pseudocapsular invasion is associated with high grade and stage disease whether detected in a surgical study or imaging such as T2-weighted MR imaging.<sup>21, 22</sup>

Several meta-analyses suggest that perineural invasion is a significant prognostic indicator, particularly in patients coupled with PSA level and biopsy Gleason score results. In the current study, we detected perineural invasion in 59.9%. Therefore, whether perineural invasion could be a reliable prognostic factor for prostate cancer treatment and clinical care is yet to be investigated. However, our study showed the high-grade and

stage disease associated with perineural invasion<sup>23-25</sup>

Vas deferens invasion is associated with an increased risk of lymph node metastasis and recurrence; it is even suggested to serve as an independent prognostic determinant for adjuvant therapy due to poor prognosis.<sup>26, 27</sup> Similarly, our study showed the high grade and stage disease associated with vas deferens invasion.

Invasion of the muscular wall of the seminal vesicles by prostate cancer is generally regarded as a marker of poor prognosis at the time of pathologic staging after radical prostatectomy.<sup>28</sup> Bilateral seminal vesicle invasion seems to represent an independent prognostic factor.<sup>29</sup> Similar to vas deferens invasion, high grade and stage disease had a relationship with seminal vesicle invasion; also, bilateral seminal vesicle invasion was higher than the left side or right side invasion (bilateral: 6.5%; left: 2.9%; right:

1.5%). However, there is still controversy as to the impact of bilateral or unilateral invasion on the prognosis; for instance, Ohori et al. reported that bilaterality did not correlate with progression.<sup>30</sup>

A study by Kapoor et al. concluded that compared with invasive phenotype (pseudocapsular invasion), EPE into the periprostatic fat (periprostatic adipose tissue) was a more important pathological feature associated with an adverse outcome and prostate cancer recurrence after prostatectomy.<sup>21</sup> Our study showed the high grade and high stage disease associated with extraprostatic extension.

The presence of lymph node metastasis was a poor prognostic variable, and long-term risk of prostate cancer death substantially increased with an estimated range of 20% and 42%.<sup>31, 32</sup> The increase in peritumoral lymphatic vessel density and/or invasion of the tumor cells in the existing peritumoral lymphatic vessels, lymphangiogenic, and growth factors appear to be the major factor in lymph node metastasis of prostate cancer.<sup>33</sup>

In the present study, more than 95% of the patients were free of LN involvement. Furthermore, single and dual LN involvements were the most prevalent patterns.

LVI is a powerful predictor of aggressive prostate cancer behavior, early biochemical failure or relapse after radical prostatectomy in all patients in different stages and grades and even in patients with pT2N0 and pT2N0 negative resection margin.<sup>34, 35</sup> Our results showed that 11.9% of the patients had positive lymphovascular invasion. Urinary bladder neck invasion is defined as the presence of neoplastic glands within the thick smooth muscle bundles of the bladder neck in microscopic investigation. Classified as pT3 disease, bladder neck involvement is a significant predictor of PSA recurrence.12 Zhuo concluded that bladder neck involvement was associated with other adverse pathologic features; however, it was not an independent predictor of PSA recurrence.<sup>36</sup> Our study showed that high grade and stage disease correlated with urinary bladder neck invasion.

The current study had some limitations. Firstly,

we did not assess the correlation between clinicopathologic parameters and survival rate. Therefore, we recommended that the five-year survival of the same population should be reported. Secondly, we did not evaluate clinical outcomes such as recurrence, required for further treatment such as radiotherapy and adjuvant hormonotherapy after surgery. Thirdly, adverse effects such as erectile dysfunction and incontinence were not examined. Fourthly, there was no access to data on prostate gland volume. Finally, PSA biochemical recurrence and metastatic recurrence were unavailable in this study.

# Conclusion

Examination of the specimen obtained from radical prostatectomy is essential for patient management and a logical adjuvant therapy.

There was a strong correlation between clinicopathologic parameters, stage, and ISUP grade group. Additionally, perineural invasion, pseudocapsular involvement, and tertiary pattern had a strong relationship with advanced age. Therefore, these variables should be used to better manage and improve the prevention and prognosis of the disease.

We recommend that future studies investigate the correlation between clinicopathologic parameters and survival rate and elucidate the importance of these variables compared to the present study design. To this end, we suggest that the five-year survival of the same population be reported.

# Acknowledgements

The authors would like to thank Shiraz University of Medical Sciences, Shiraz, Iran and the Center for Development of Clinical Research of Nemazee Hospital and Dr. Nasrin Shokrpour for editorial assistance.

# **Conflicts of Interest**

None declared.

# References

1. Bashir MN. Epidemiology of prostate cancer. *Asian Pac J Cancer Prev.* 2015;16(13):5137-41.

- Chang BL, Spangler E, Gallagher S, Haiman CA, Henderson B, Isaacs W, et al. Validation of genomewide prostate cancer associations in men of African descent. *Cancer Epidemiol Biomarkers Prev.* 2011; 20(1):23-32. doi: 10.1158/1055-9965.EPI-10-0698.
- 3. Zeegers MP, Kiemeney LA, Nieder AM, Ostrer H. How strong is the association between CAG and GGN repeat length polymorphisms in the androgen receptor gene and prostate cancer risk? *Cancer Epidemiol Biomarkers Prev.* 2004;13(11 Pt 1):1765-71.
- Lange EM, Sarma AV, Ray A, Wang Y, Ho LA, Anderson SA, et al. The androgen receptor CAG and GGN repeat polymorphisms and prostate cancer susceptibility in African-American men: results from the Flint Men's Health Study. *J Hum Genet*. 2008; 53(3):220-6. doi: 10.1007/s10038-007-0240-4.
- Akbari ME, Hosseini SJ, Rezaee A, Hosseini MM, Rezaee I, Sheikhvatan M. Incidence of genitourinary cancers in the Islamic Republic of Iran: a survey in 2005. Asian Pac J Cancer Prev. 2008;9:549-52.
- Talaiezadeh A, Tabesh H, Sattari A, Ebrahimi S. Cancer incidence in southwest of iran: first report from khuzestan population-based cancer registry, 2002-2009. Asian Pac J Cancer Prev. 2013;14:7517-22.
- Littrup PJ, Williams C, Egglin T, Kane R. Determination of prostate volume with transrectal US for cancer screening. Part II. Accuracy of in vitro and in vivo techniques. *Radiology*. 1991;179:49-53.
- 8. Mazzucchelli R, Santinelli A, Lopez-Beltran A, Scarpelli M, Montironi R. Evaluation of prognostic factors in radical prostatectomy specimens with cancer. *Urol Int.* 2002;68:209-15.
- 9. Banerjee S, Dey RK, Rout JK, Mukherjee A, Biswas S, Gupta R. Can levels of urinary matrix metalloproteinases (mmps) act as an alternative to gleason's scoring in prostatic malignancies. *J Evol Med Dent Sci.* 2017;6(16):1281-5.
- Montironi R, van der Kwast T, Boccon-Gibod L, Bono AV, Boccon-Gibod L. Handling and pathology reporting of radical prostatectomy specimens. *Eur Urol.* 2003;44:626-36.
- Epstein JI, Zelefsky MJ, Sjoberg DD, Nelson JB, Egevad L, Magi-Galluzi C, et al. A contemporary prostate cancer grading system: a validated alternative to the Gleason score. *Eur Urol.* 2016;69:428-35. doi: 10.1016/j.eururo.2015.06.046.
- Kench JG, Clouston DR, Delprado W, Eade T, Ellis D, Horvath LG, et al. Prognostic factors in prostate cancer. Key elements in structured histopathology reporting of radical prostatectomy specimens. *Pathology*. 2011;43:410-9. doi.org/10.1097/PAT.0b013 e328348a6b3.
- 13. Chen RC, Rumble RB, Jain S. Active surveillance for the management of localized prostate cancer (Cancer Care Ontario guideline): American Society of Clinical Oncology clinical practice guideline endorsement

summary. J Oncol Pract. 2016;12:267-9.

- Muralidhar V, Ziehr DR, Mahal BA, Chen YW, Nezolosky MD, Viswanathan VB, et al. Association between older age and increasing Gleason score. *Clin Genitourin Cancer*. 2015;13:525-30. e523. doi: 10.1016/j.clgc.2015.05.007.
- Barakzai MA. Prostatic adenocarcinoma: A grading from Gleason to the new grade-group system: A historical and critical review. *Asian Pac J Cancer Prev.* 2019;20(3):661-6.
- Montironi R, Mazzucchelli R, Scarpelli M, Lopez-Beltran A, Mikuz G, Algaba F, et al. Prostate carcinoma II: prognostic factors in prostate needle biopsies. *BJU Int.* 2006;97(3):492-7. doi: 10.1111/j.1464-410X.2006.05973.x.
- Hattab EM, Koch MO, Eble JN, Lin H, Cheng L. Tertiary Gleason pattern 5 is a powerful predictor of biochemical relapse in patients with Gleason score 7 prostatic adenocarcinoma. *J Urol.* 2006;175:1695-9.
- Whittemore DE, Hick EJ, Carter MR, Moul JW, Miranda-Sousa AJ, Sexton WJ. Significance of tertiary Gleason pattern 5 in Gleason score 7 radical prostatectomy specimens. *J Urol.* 2008;179:516-22.
- Koizumi A, Narita S, Nara T, Takayama K, Kanda S, Numakura K, et al. Incidence and location of positive surgical margin among open, laparoscopic and robotassisted radical prostatectomy in prostate cancer patients: a single institutional analysis. *Jpn J Clin Oncol.* 2018;48(8):765-70. doi: 10.1093/jjco/hyy092.
- 20. Zhang L, Wu B, Zha Z, Zhao H, Yuan J, Jiang Y, et al. Surgical margin status and its impact on prostate cancer prognosis after radical prostatectomy: a meta-analysis. *World J Urol.* 2018:1-13.
- 21. Cuni X, Haxhiu I, Cuni H, Xhani M, Bezhani E. TRUS guided prostate biopsy and our post-procedure complications. *BJU Int.* 2013;112. doi.org/10.1111/ bju.12292.
- 22. Bonde AA, Korngold EK, Foster BR, Westphalen AC, Pettersson DR, Troxell ML, et al. Prostate cancer with a pseudocapsule at MR imaging: a marker of high grade and stage disease? *Clin Imaging*. 2016;40(3):365-9. doi: 10.1016/j.clinimag.2015.12.015.
- 23. Cozzi G, Rocco BM, Grasso A, Rosso M, Abed El Rahman D, Oliva I, et al. Perineural invasion as a predictor of extraprostatic extension of prostate cancer: a systematic review and meta-analysis. *Scand J Urol.* 2013;47:443-8.
- Harnden P, Shelley MD, Clements H, Coles B, Tyndale-Biscoe RS, Naylor B, et al. The prognostic significance of perineural invasion in prostatic cancer biopsies: a systematic review. *Cancer*. 2007;109(1):13-24.
- 25. DeLancey JO, Wood Jr DP, He C, Montgomery JS, Weizer AZ, Miller DC, et al. Evidence of perineural invasion on prostate biopsy specimen and survival after radical prostatectomy. *Urology*. 2013;81:354-7.
- 26. Yigit N, Karslioglu Y, Kurt B. Vas deferens invasion:

A neglected issue in the sampling of radical prostatectomy materials. *Can J Urol.* 2014;8:E554. doi: 10.5489/cuaj.1802.

- Jang WS, Yoon CY, Kim KH, Kang YJ, Shin SJ, Cho NH, et al. Prognostic significance of vas deferens invasion after radical prostatectomy in patients with pathological stage T3b prostate cancer. *Ann Surg Oncol.* 2017;24:1143-9. doi: 10.1245/s10434-016-5653-x.
- Potter SR, Epstein JI, Partin AW. Seminal vesicle invasion by prostate cancer: prognostic significance and therapeutic implications. *Rev Urol.* 2000;2:190.
- Lee HJ, Han JH, Lee DH, Nam JK, Kim TN, Chung MK, et al. Does bilateral seminal vesicle invasion at radical prostatectomy predict worse prognosis than unilateral invasion among patients with pT3b prostate cancers? *Int J Urol.* 2016;23:758-63. doi.org/10.1111/ iju.13144.
- Ohori M, Wheeler TM, Kattan MW, Goto Y, Scardino PT. Prognostic significance of positive surgical margins in radical prostatectomy specimens. *J Urol.* 1995;154: 1818-24.
- Eggener SE, Scardino PT, Walsh PC, Han M, Partin AW, Trock BJ, et al. Predicting 15-year prostate cancer specific mortality after radical prostatectomy. *J Urol.* 2011;185:869-75.
- Abdollah F, Karnes RJ, Suardi N, Cozzarini C, Gandaglia G, Fossati N, et al. Impact of adjuvant radiotherapy on survival of patients with node-positive prostate cancer. *J Clin Oncol.* 2014;32(35):3939-47.
- Datta K, Muders M, Zhang H, Tindall DJ. Mechanism of lymph node metastasis in prostate cancer. *Future Oncol.* 2010;6(5):823-36. doi: 10.2217/fon.10.33.
- 34. Mitsuzuka K, Narita S, Koie T, Kaiho Y, Tsuchiya N, Yoneyama T, et al. Lymphovascular invasion is significantly associated with biochemical relapse after radical prostatectomy even in patients with pT2N0 negative resection margin. *Prostate Cancer Prostatic Dis.* 2015;18(1):25-30. doi: 10.1038/pcan.2014.40.
- Luo HL, Chiang PH, Chen YT, Cheng YT. Lymphovascular invasion is a pathological feature related to aggressive cancer behavior and predicts early recurrence in prostate cancer. *Kaohsiung J Med Sci.* 2012;28:327-30. doi.org/10.1016/j.kjms. 2011.10.007.
- 36. Zhou M, Reuther AM, Levin HS, Falzarano SM, Kodjoe E, Myles J, et al. Microscopic bladder neck involvement by prostate carcinoma in radical prostatectomy specimens is not a significant independent prognostic factor. *Mod Pathol.* 2009;22(3):385. doi: 10.1038/modpathol.2008.190.